

Oral Cancer Detection Report

Prediction Results

Parameter	Value
Prediction	Risk (Cancer)
Confidence	82.62%
Pain Level	Mild
Bleeding	Yes
Swelling	Moderate
Duration	7
History	none
Habits	Alcohol, Smoking
Smoking Years	1
3 Finger Trismus Test	Pass
Pain Opening Mouth	Yes
Extra Details	h

Clinical Observation

Parameter	Observation
Location	Left lateral border of the tongue
Coloration	Ulcerated red area
Surface	Ulcerated with induration
Approximate Size	2.0 x 1.5 cm
Suggested Stage	T1

Summary

Based on the uploaded image and provided symptoms, the system predicts a HIGH RISK of oral cancer. Clinical observation suggests the lesion is located at Left lateral border of the tongue, with a surface described as Ulcerated with induration and coloration as Ulcerated red area. The approximate size is 2.0 x 1.5 cm, and the suggested stage is T1. It is strongly recommended to consult a specialist for further evaluation and management.

Patient Uploads

Patient Uploaded Image

Parameter	Image
Uploaded image	
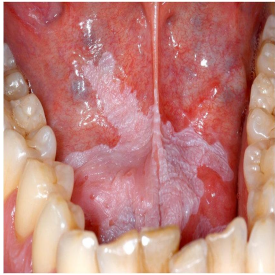

Detected lesion pattern	<i>This Feature is under Development...</i>